Urinary cytology in bladder cancers

Şenol ERGÜNEY', Ali ACAR', Recai GÜRBÜZ', Salim GÜNGÖR², Dilek BİTİK²

Depts. of Urology and, Pathology, Medical School of Selçuk Universiry, Konya, TURKEY

A prospective study was done to explore the reliability of urinary cytologic examination of 40 cases of transitional cell carcinoma seen at this institution for the period 1991 to 1993. A specificity of 97% sensitivity of 80%, false negative rate of 12.5% were obtained. A single blind review of cytologic and histologic material from 24 of the cases was also performed for evaluation of the cytologic criteria employed for the grading of tumors. Cythohistologic results of grade 1 lesions was unreliable, whereas the results of grades 2 and 3 lesions were reasonably good. [Turk J Med Res 1994; 12(6): 232-235]

Key Words: Cytology, Bladder cancer

Urinary cytologic examination is an accepted laboratory test for screening and follow up of patients with bladder tumors. Because of a lack of morphologic alterations in the low grade tumor, this tumor is not easily identifiable by cytologic examination. Several studies have demonstrated a good correlation between histologic grade and stage, underscoring the necessity of accurate grading (1,2).

We have prospectively explored the sensitivity and specifity of urinary cytologic examination as done in our institution on 40 cases of bladder cancers. Because we routinely perform cytologic grading for correlation with histologic grading, we reviewed our grading system in 24 cases in which cytologic and histologic examination could be simultaneously performed in a blind fashion. Our cytologic criteria for grading are shown in Table 1. The histologic features were graded according to the World Health Organization (WHO) classification. The results of urinary cytologic examination in a total of 40 cases of bladder cancers along with cytohistologic correlation of 24 cases were presented.

Received: Oct. 2, 1994

Accepted: Oct. 29,1994

Correspondence: Şenol ERGÜNEY Fatih Man. Hisartaşı Sok. Rehber Sitesi B Blok D:6 42300 Konya, TURKEY

MATERIALS AND METHODS

Between the years 1991 and 1993, cytology was performed in 40 bladder cancers, ail of which have been included in this study. The urinary cytologic examination was performed at the cytopathology laboratory. During the same period urinary cytologic examination was performed on 247 other urologic cases, of which 240 cases were correctly identified as benign and were false positives.

All of the 40 cases of transitional cell carcinoma (TCC) were located in the bladder. The cytologic examination was performed on voided urine specimens and bladder washing specimens.

Fresh or refrigerated voided urine specimens were prepared with standardized semiquantitative cytocentrifugation preparations as described previously and stained with the hematoxilen-eosin (3). Millipore membrane filter preparations were made in a few instances, when the specimen was hypocellular at the time of initial diagnosis.

The cytologic material was screened by a cytotechnologist and reviewed by a pathologist. Urothelial neoplasms were identified and graded according to criteria in Table 1. The sensitivity and specifity were calculated.

Cytologic materials from 24 cases were reviewed and graded by a pathologist with the criteria listed in Table 1. Representative cytologic and histologic findings are shown in Figures 1 to 3. In some cases, intermediate grades I to II and II to III were more ap-

Turk J Med Res 7994; 12 (6)

232

URINARY CYTOLOGY IN BLADDER CANCERS

Table 1. Criteria for cytologic grading of bladder cancer

	Cyte	Cytologic Grading	
Morphologic Features	I		II
Background	Clean	Clean	Dirty, tumor diathesis
Cellular arrangement	Large fragments of transitional epithelium	Large fragments of transitional epithelium single cells Nuclear crowding and overlap	Large fragments and numereous single cells Syncitia* Cannibalism"
Nuclear features		ovenap	
Nuclear membrane	Regular, round and oval	Minimal membrane irregularity	Marked membrane irreg-larity
Chromatine	Finely granular	Finely granular, evenly distributed	Increased chromatin coarsely granular, unevenly distrtbuted
Nucleolus	Occasional micro nucleoli	Variable micro nucleoli	Macronucleoli
Cytoplasmic features	Cell maturation present	Moderate degree of maturation	Maturation absent Squamoid feat Glandular feature

Loss of cell borders Cell in cell arrangement

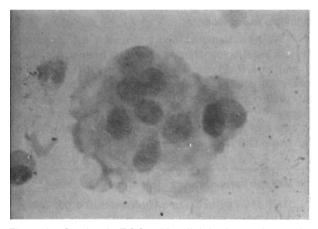

Figure 1. Grade 1 TCC with slightly hyperchromatic (H.E.xl 000)

propriate when there was a mixture of cellular patterns.

Histologic material consisted of both biopsy and cystectomy specimens obtained within a year after the cytologic specimens. The slides were reviewed by a pathologist without knowledge of previous grade or clinical history. Patterns of growth and any associated atypia were noted in each case.

RESULTS

As presented in Table 2, 32 of 40 bladder cancers were correctly identified on cytologic examination. Three cases were suspicious, 5 cases had negative cytologic findings. The five negatives included one grade III, one grade II, and three grade I TCCs. There

Turk J Med Res 1994; 12 (6)

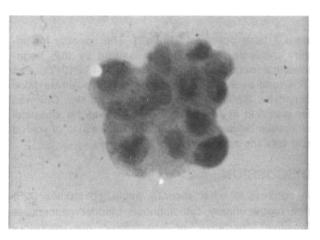

Figure 2. Grade 2 TCC with pleomorphyc and moderate hyperchromatic (H.E.xl 000)

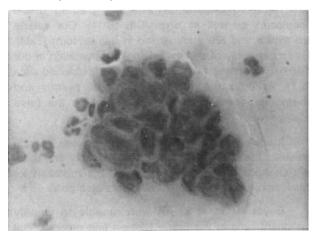

Figure 3. Grade 3 TCC with hyperchromatic macronucleoli and extremely pleomorphic (H.E.xl 000)

Table 2. Histologic diagnosis of 40 cases of bladder cancer

	Cytologic diagnosis			
Histologic diagnosis	Positive	Suspicious	Negative	
Grade 1	10	1	3	
Grade 2	10	1	1	
Grade 3	12	1	1	
Total	32	3	5	

Table 3. False positive findings on cytologic examination

No of cases	Cytologic diagnosis	Comments
2	MI	Repeat cytologic examination negative, cystoscopy negative
2	MI	Cystoscopy negative, histologic examination negative
1	MI	Lithiasis
1	MI	Cystitis and lithiasis
1	MI	Chemotherapy

were 7 false positives (Table 3). The specifity for urinary cytologic examination measured by true negatives/true negatives+false positives (240/240+7), was 97%, and sensitivity (true positives/true positives+false negatives, 32/32+8) was 80% for all grades. CIS was no identified in all instances. There was no statistical difference between the cytodiagnostic results of voided and washing specimens.

DISCUSSION

In contrast to other recently published studies (4,5) that report urinary cytodiagnosis bladder cancers as "positive", "negative" or "suspicious", our laboratory grades lesions for the purpose of correlating cytologic results with surgical pathological findings. The literature has reported cellular criteria **for** grading these neoplasms as well as atypia/CIS (8.11) Our criteria are similar and are summarized in tabular form (Table 1). The specifity of urinary cytologic examination in our material compares favorably with other published data (6,7), as does the sensitivity lithiasis, cystitis and chemotherapeutic changes contributed to the false positive rate.

It appears from our study that the grade I lesion presents the greatest problem, for not only are reactive changes due to lithiasis and cystitis mistaken for this lesion, but histologic correlation is also poor.

Beyer Boon et al (6) were unable to identify malignant cells in the grade I lesion and reported that the efficacy of urinary cytologic examination improved with the higher grades, Esposti and Zajicek (7,8) emphasized the same point. Our experience is similar to theirs.

Rubben et al (12) compared cytohistologic grading in 300 cases. Their results differ markedly from our own in that they considered 50% of histologic grade III lesions that were either grade II or grade I cytologically. In our data, grade II and III lesions showed good cytohistologic correlation.

The growth pattern of the various lesions demonstrated that pratically all of our grade II to III and grade III lesions were infiltrative, which is similar to previously published data (1,2,4). There was either squamous or glandular differentiation in more than 50% of grade III and grade II to III lesions we studied, a feature first recognized by Suprun and Bitterman (11). If identified in urinary cytologic examination, this differentiation almost always indicates a grade III lesion.

There are various classifications (9,10) for cytologic grading, but the major advantage of our system to the clinican is that the cytologic report is similar to the surgical pathological report. In our experience the grade I TCC can only be suspected; grade II TCC is identified with more certainty, and there is no difficulty in diagnosing grade III lesions on urinary cytologic examination.

We have demonstrated that urinary cytodiagnosis: (1) can reliably identify and urothelial neoplasms grade II and above (2) can identify CIS in up to 100% of cases (3) is more sensitive than histologic examination in certain circumtances, eg., denuded epithelium on biopsy (4) is less sensitive than histologic examination in cases of multiple lesions and (5) cannot always differentiate CIS from invasive grade IIITCC.

Mesane kanserlerinde idrar sitolojisi

1991-1993 yılları arasında kurumumuzda görülen 40 tranzisyonel hücreli karsinom vakasında idrarın sitolojik muayenesinin güvenilirliğini araştırmak için prospektif bir çalışma yapıldı. Spesifite %97, sensitive %80, false negatiflik oranı ise % 12.5 olarak bulundu. Tumor derecelemesi amacıyla tesis edilmiş olan sitolojik kriterlerin değerlendirilmesi için 24 vakada sitolojik ve histolojik materyal tek kor olarak gözden geçirildi. Grade I lezyonlarda sitoloji sonuçları güvenilir olmamasına karşın grade II ve III lezyonların sonuçları oldukça iyiydi [TurkJMedRes 1994; 12(6): 232-235]

REFERENCES

- Jewett HJ, King LR, Shelley WM. A study of 365 cases of infiltrating bladder cancer: Relation of certain pathological characteristics to prognosis after extirpation. J Urol 1974; 92:668-78.
- Makinen J, Collan Y, Heikkinen A. Transitional cell tumors of the urinary bladder: he histologic grade (WHO) and the clinical stage (UICC). Eur Urol 1978; 4:176-81.

Turk J Med Res 7994; 12 (6)

URINARY CYTOLOGY IN BLADDER CANCERS

- Schumann GB, Weiss MA. Renal and urinary tract cytology and its histopathological bases. Philadelphia: JB Lippincott, 1981:3-5.
- 4. Kern WH. The grade and pathologic stage of bladder cancer. Cancer 1984; 53:1185-9.
- Murphy WM, Soloway MS, Jukkola AF et al. Urinary cytology and bladder cancer: The cellular features of transitional cell neoplasms. Cancer 1984; 53:1555-65.
- Beyer-Boon ME, de Voogt HJ, vander Velde EA et al. The efficacy of urinary cytology in the detection of urothelial tumors. Urol Res 1978; 6:3-12.
- Esposti PL, Zajicek J. Grading of transitional cell neoplasms of the urinary bladder from smears of bladder washings. Acta Cytol 1972; 16:529-37.

- Esposti DL, Moberger G, Zajicek J. The cytologic diagnosis of transitional cell tumors of urinary bladder and its histologic basis. Acta Cytol 1970; 14:145-55.
- Koss L. Tumors of the urinary bladder: Atlas of Tumor Pathology. Washington DC: AFIP, 1975:24,36-38,50,64-69.
- Rife CC, Farrow GM, Utz DC. Urinary cytology of transitional cell neoplasms. Urol Clin North Am 1979; 6:599-612.
- Mostofi FK. Histologic typint of urinary bladder tumors. Geneva: WHO 1973:17.
- Rubben H, Bubenzer J, Bokenkamp K et al. Grading transitional cell tumors of the urinary tract by urinary cytology. Urol Res 1979; 7:83-91.